61-jarige vrouw

2008^{mei} Koorts en pancytopenie
Reumatoïde artritis
Prednison, azathioprine, etanercept
Hb 5.8 mmol/L; L $1.4 \times 10^9/L$;
T $42 \times 10^9/L$

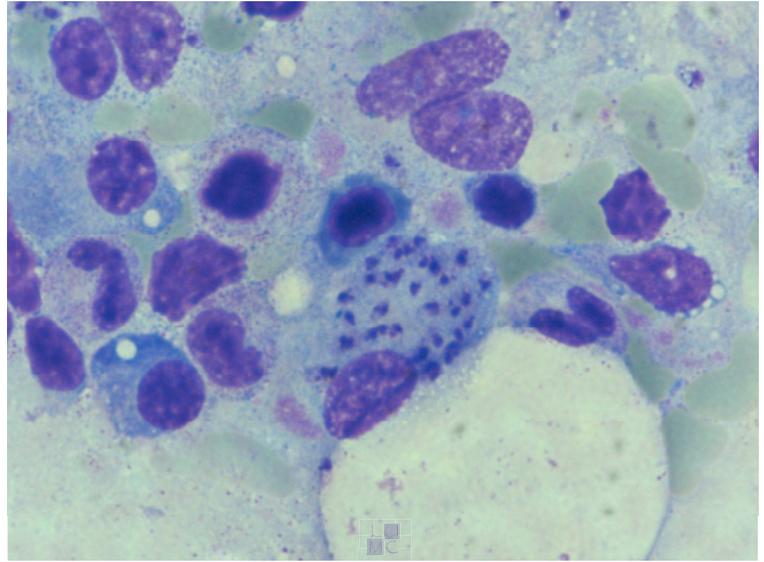

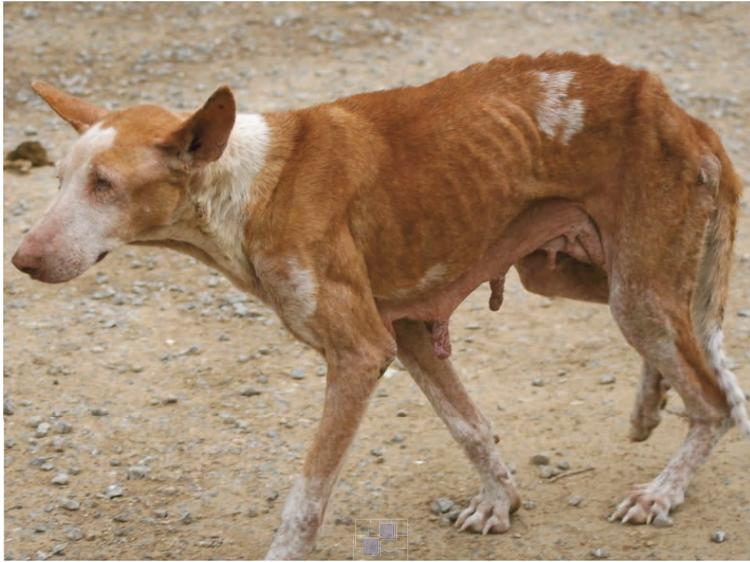

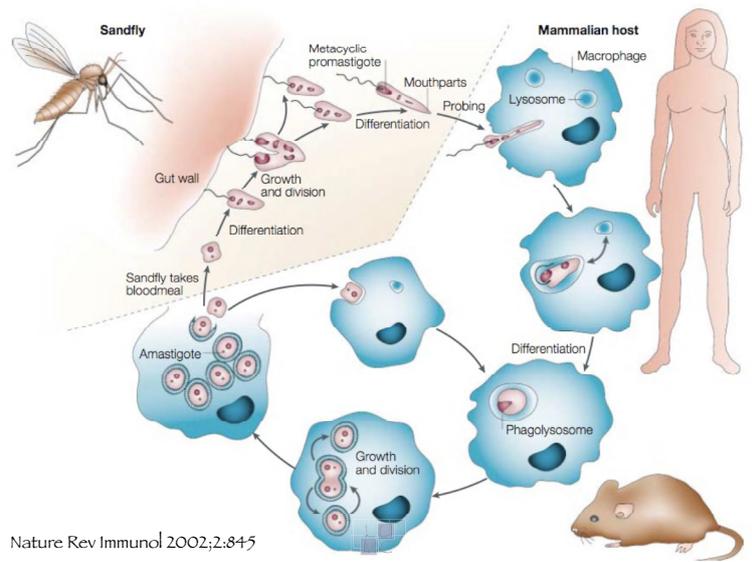

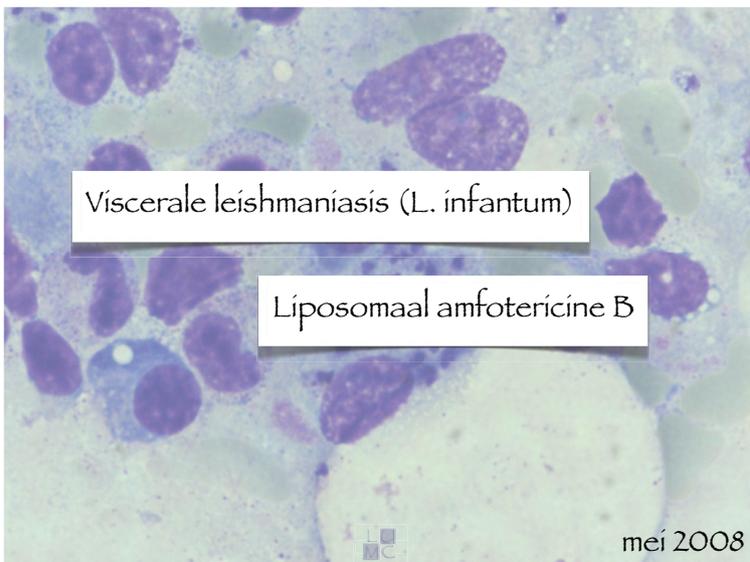

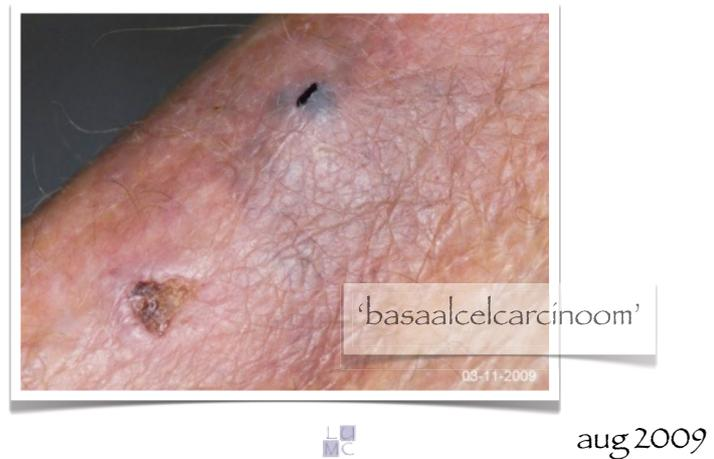

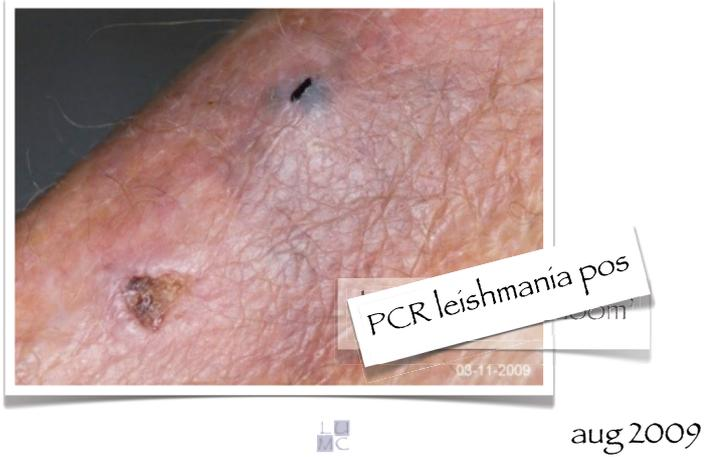

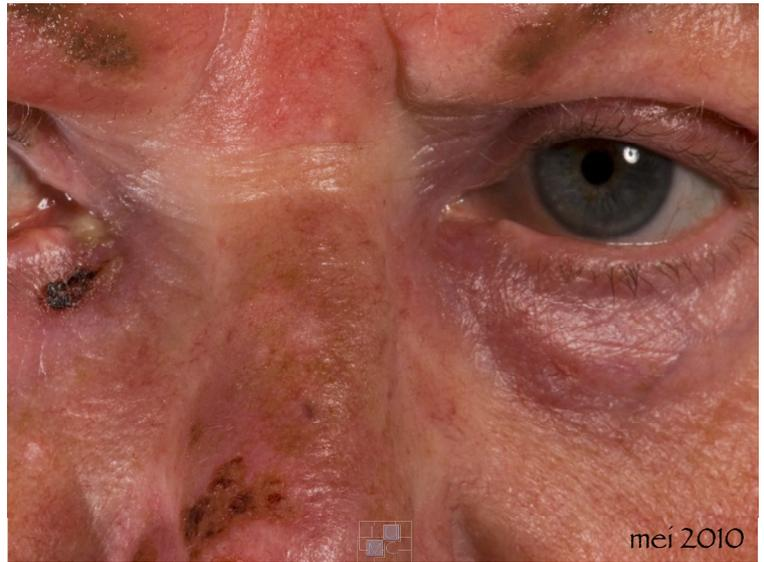

2008 ^{mei}	
2009 ^{aug}	
2010 ^{mei}	





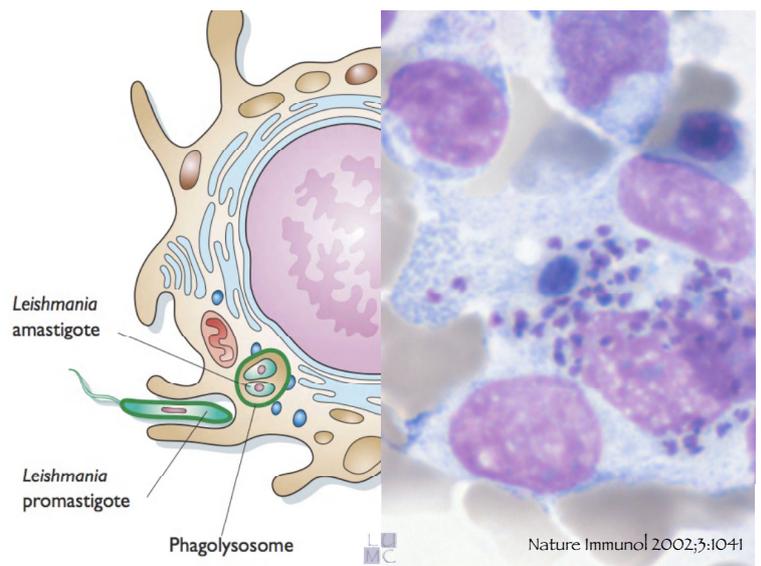

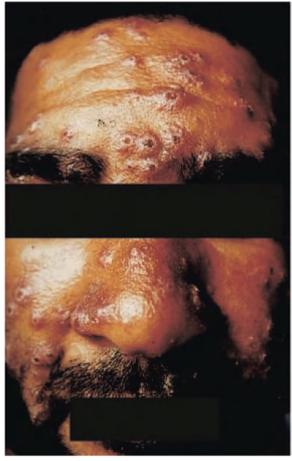

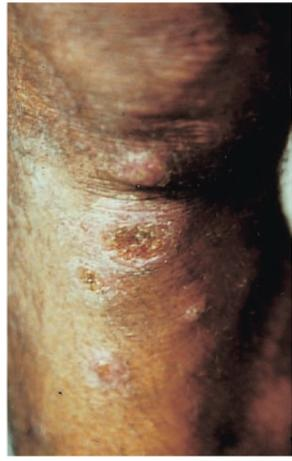

J Infect Dis 2002;186:1829



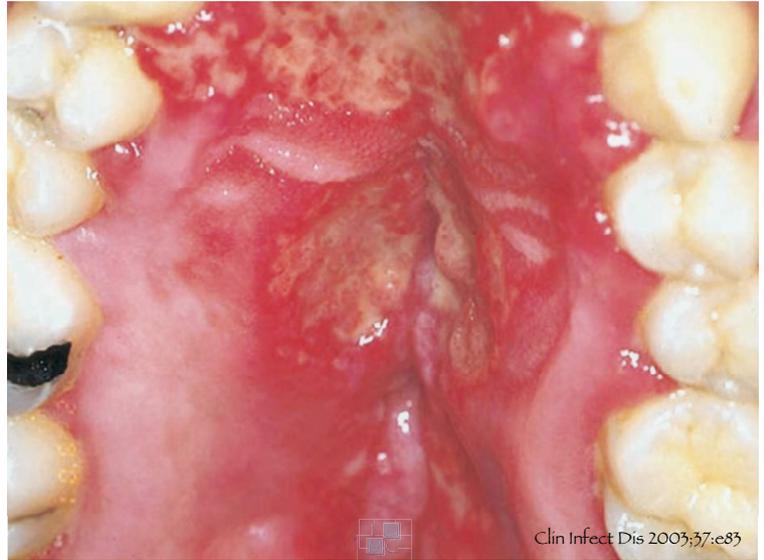

Clin Infect Dis 2003;37:e83

Gedissemineerde cutane leishmaniasis

- Endemisch gebied leishmaniasis
- Gemengd beeld van acneïforme, papulaire, nodulaire, ulceratieve laesies (mucosale afwijkingen)
- Gestoorde cellulaire immuniteit



Leishmania diagnostiek

- Microscopie
- Kweek
- Serologie
- PCR (detectie vs differentiatie)



Liverpool Parasitology
Liverpool Medical Centre